Spontaneous fractures in metatastatic bone, in large skeletal segments, must be always stabilized when the clinical condition allows.

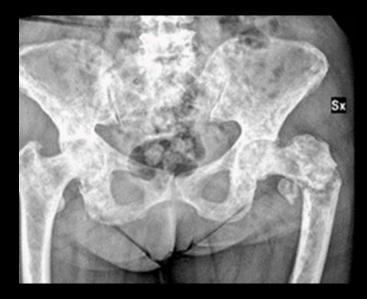

Even in tumor diseases, the quality of life must be maintained high.

1

Woman, 82 years old (august 2016). Sub-trochanteric fracture of the left femur.

Total-body metastatic invasion. (1)
Decision of surgical stabilization with long nail

X-ray control after surgery (2)

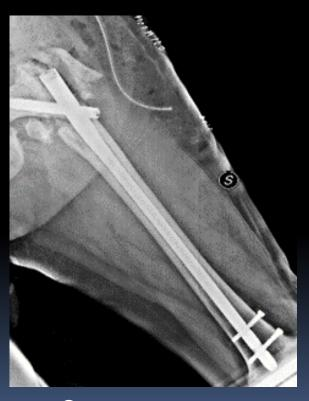

Charging starts with crutches after 10 days.

X-ray control after 1 month (3)

X-ray control after 4 months (4)

Today... she walks.

Even in front of the cancer disease has to be respected the dignity of the person

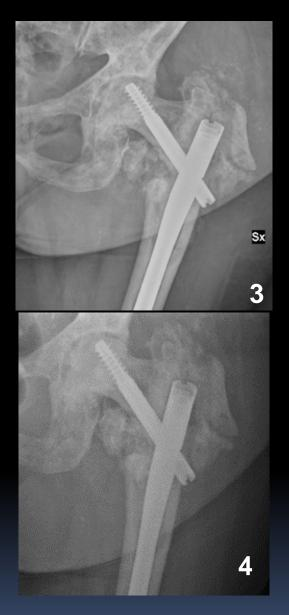

Roberto Urso MD – Ortophedic Surgeon www.robertourso.it

robertourso@robertourso.it